

C.L.U.E EXAM

Cardiopulmonary Limited Ultrasound Exam

PLAX

SITE POSITION

NORMAL

ABNORMAL

1



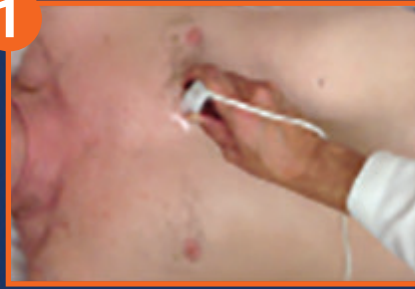

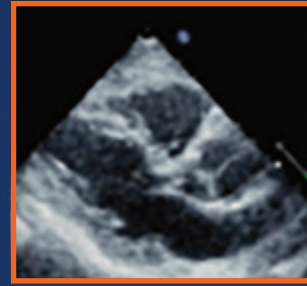

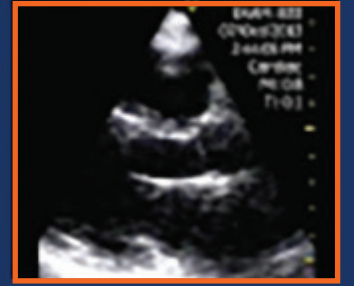

LEFT LUNG

2



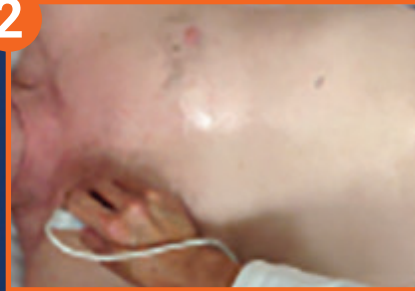

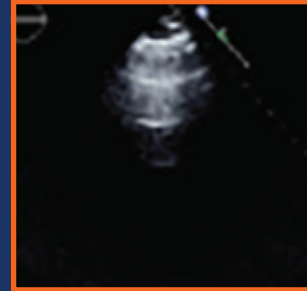

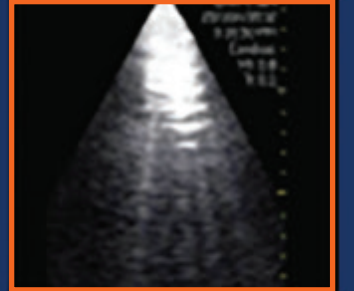

RIGHT LUNG

3



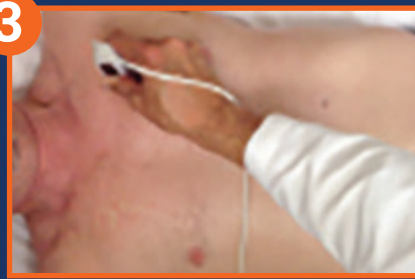

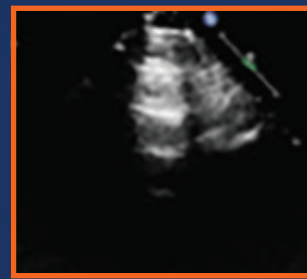

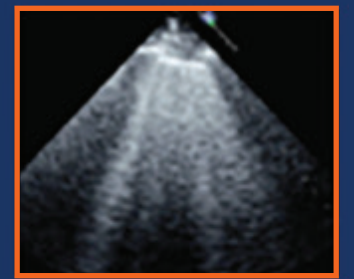

LUNG POSTERIOR LATERAL

4



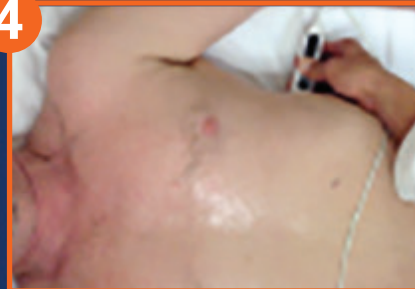

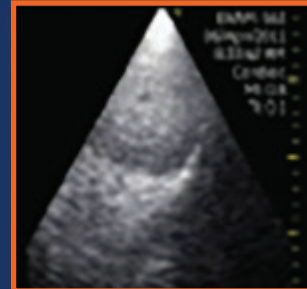

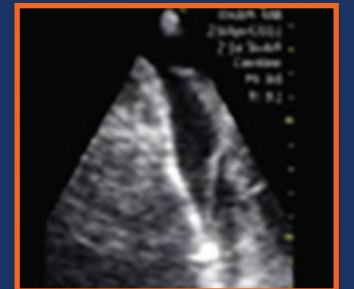

PLEURAL EFFUSION

5



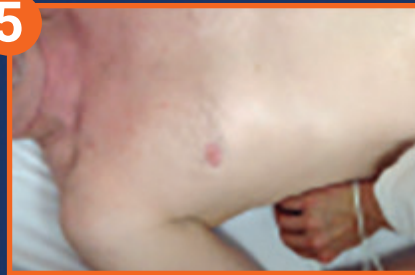

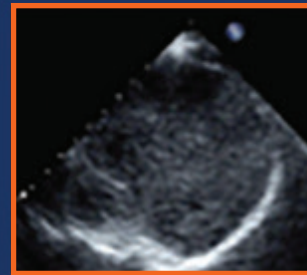

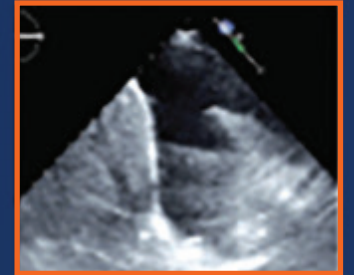

SUBCOSTAL U CHAMBER

6



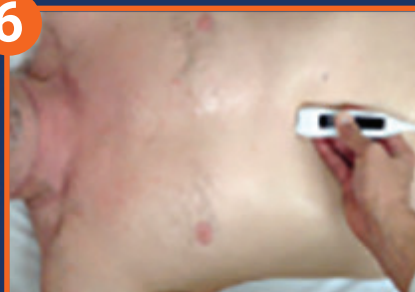

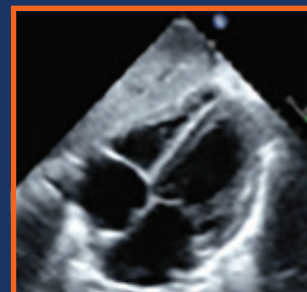

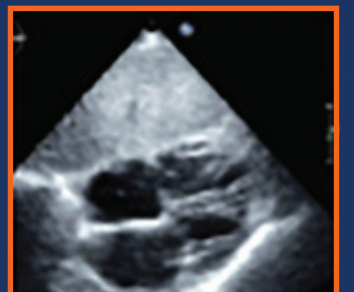

SUBCOSTAL IVC

7



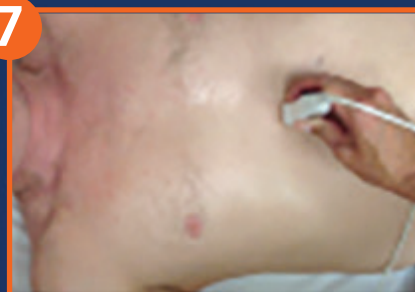

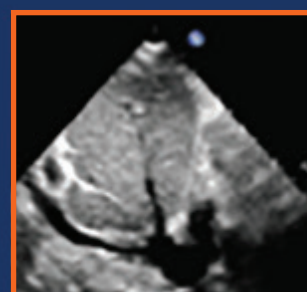

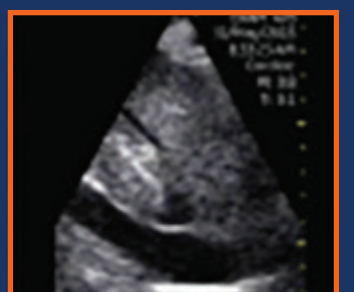

J. Ultrasound Med 2015; 34 1683-1690



POCUS™
Point-of-Care Ultrasound
Certification Academy

The Point-of-Care Ultrasound (POCUS) Certification Academy™ exists to provide physicians and advanced care providers the opportunity to collaborate in the shared mission of improving global health and setting the standards of excellence in POCUS.

Pocus.org/Tips